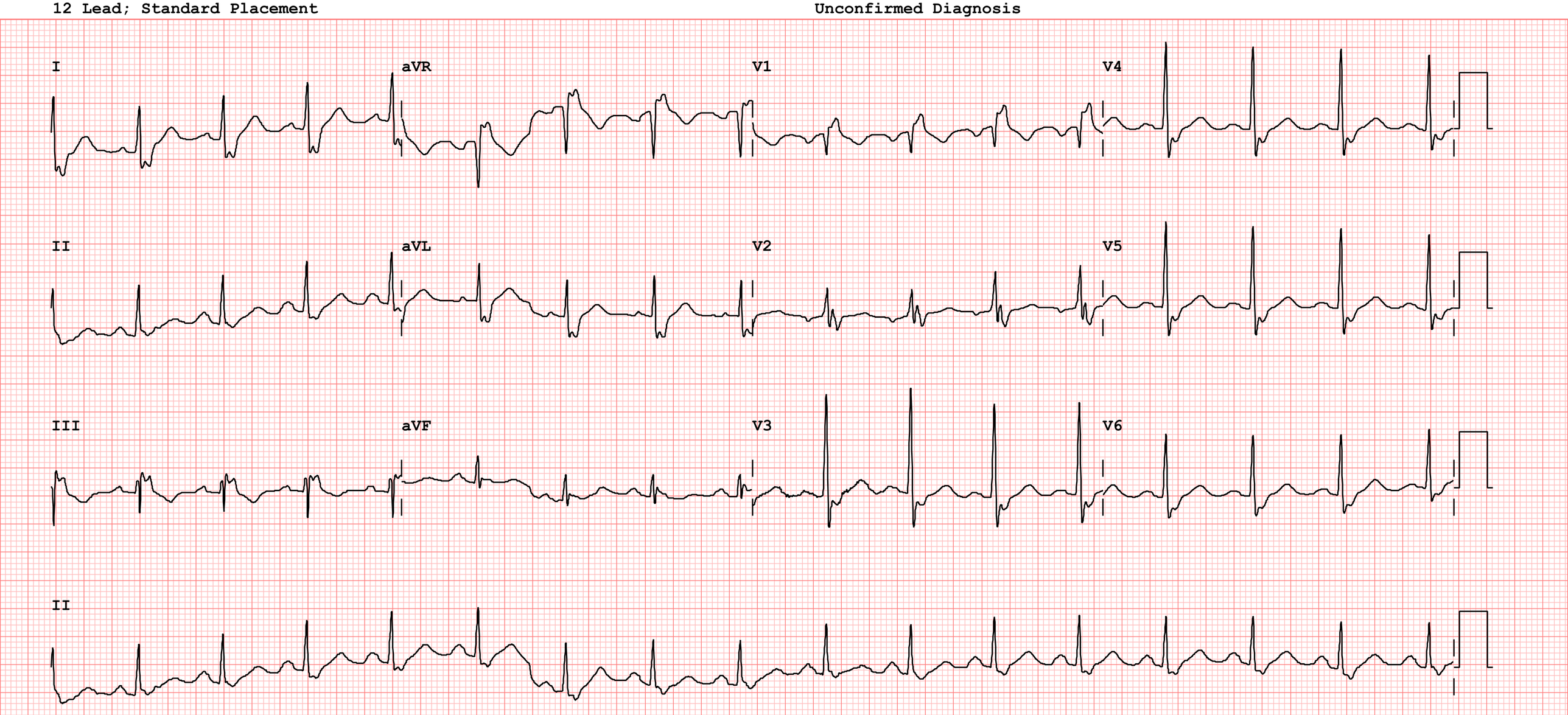
RAO NARASIMHARAO 29/07/2024 11:55:15

78 Years Male SRINIVASA HEART CENTRE,HNK,WGL.

| | | | |
|---|---|---|---|
| Rate | 98 | . SINUS RHYTHM | normal P axis, V-rate 50- 99 |
| RR | 612 | . PROBABLE LEFT ATRIAL ENLARGEMENT | P >50mS, <-0.10mV V1 |
| PR | 177 | . RIGHT BUNDLE BRANCH BLOCK | QRSd>120, terminal axis(90,270) |
| QRSD | 143 | . BASELINE WANDER IN LEAD(S) I,II,aVR | |
| QT | 371 | | |
| QTcB | 474 | | |
| QTcF | 437 | | |
| --AXIS-- | | | |
| P | 54 | | |
| QRS | 44 | - ABNORMAL ECG - | |
| T | 19 | | |

12 Lead; Standard Placement Unconfirmed Diagnosis




Device: Speed: 25 mm/sec Limb: 10 mm/mV Chest: 10.0 mm/mV F 60~ 0.15-150 Hz 100B CL P?